Block 102-PMS

histology practical lesson 6

Epithelium 2

1 – Stratified squamous epithelium(keratinized):





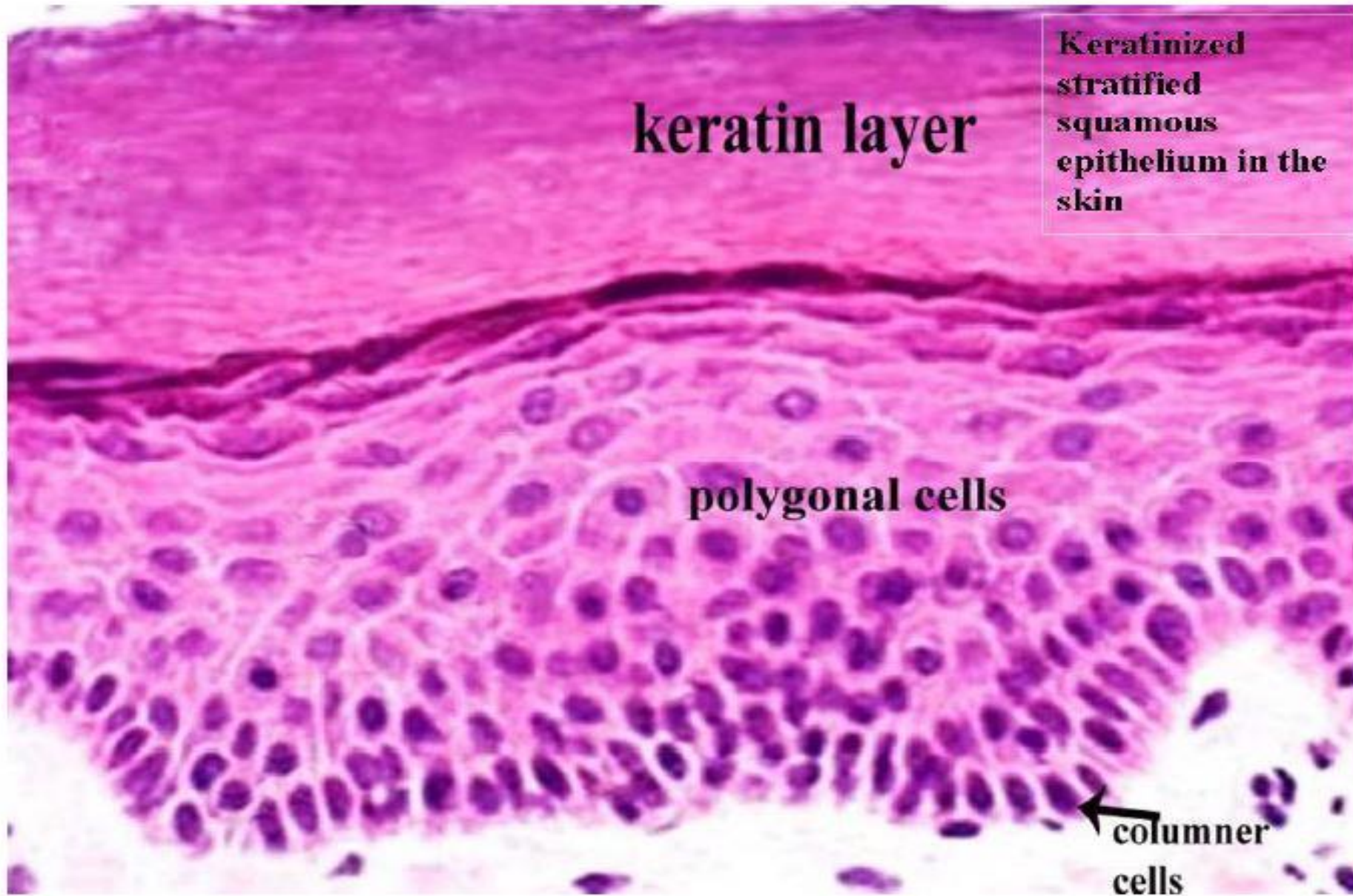

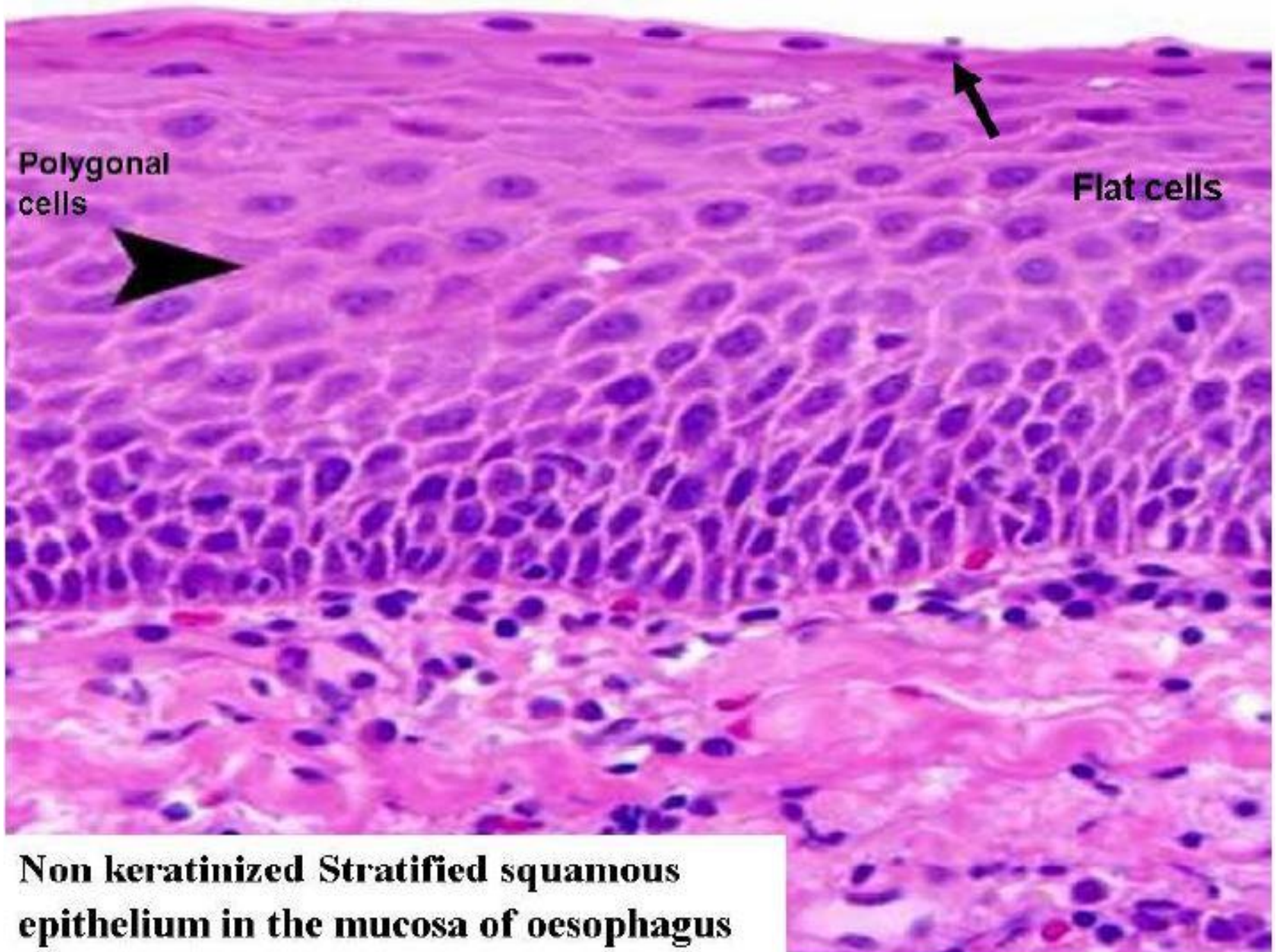

3 – Transitional epithelium:





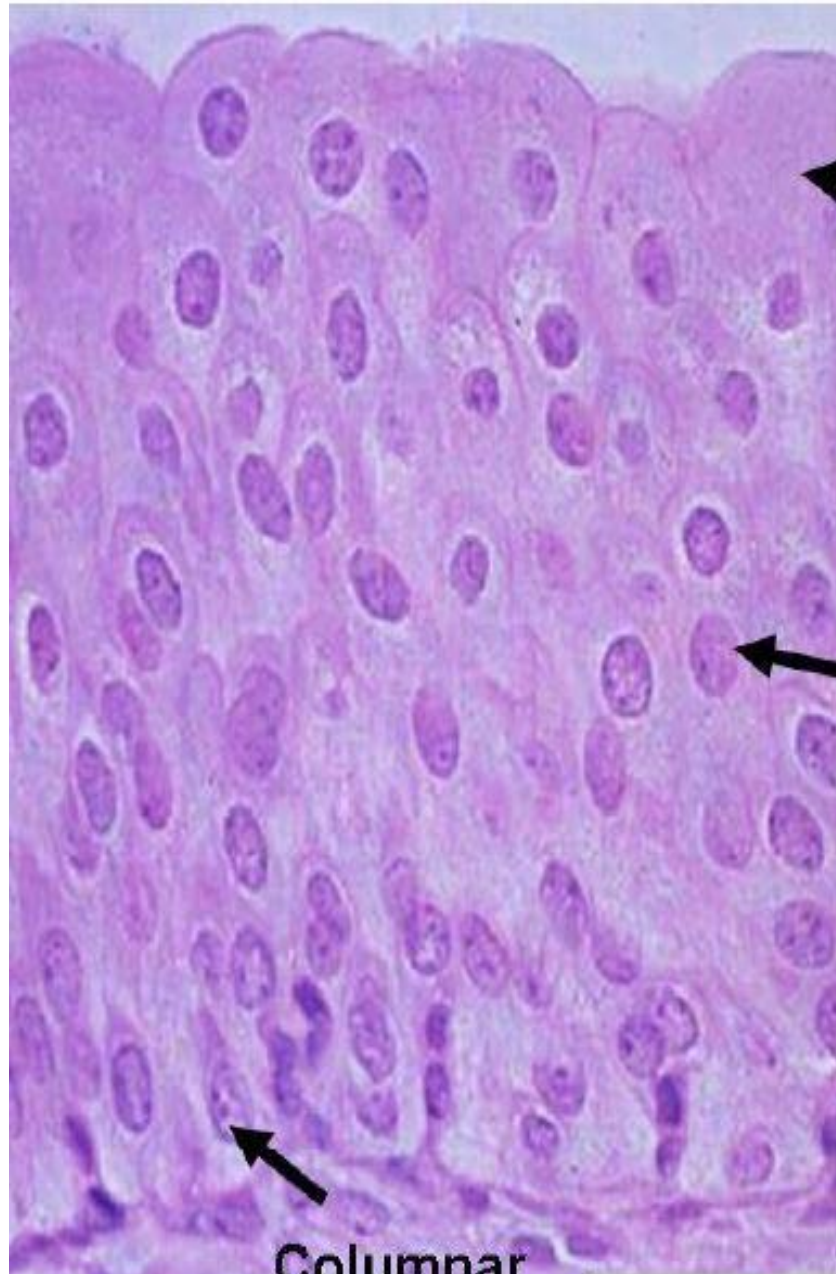

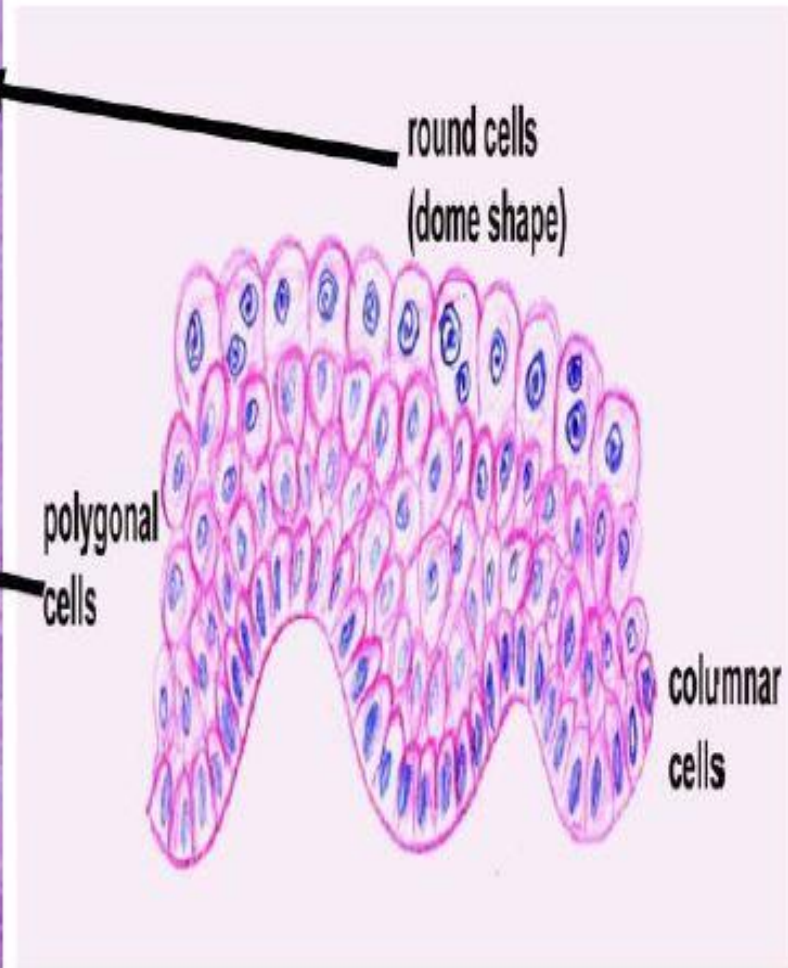

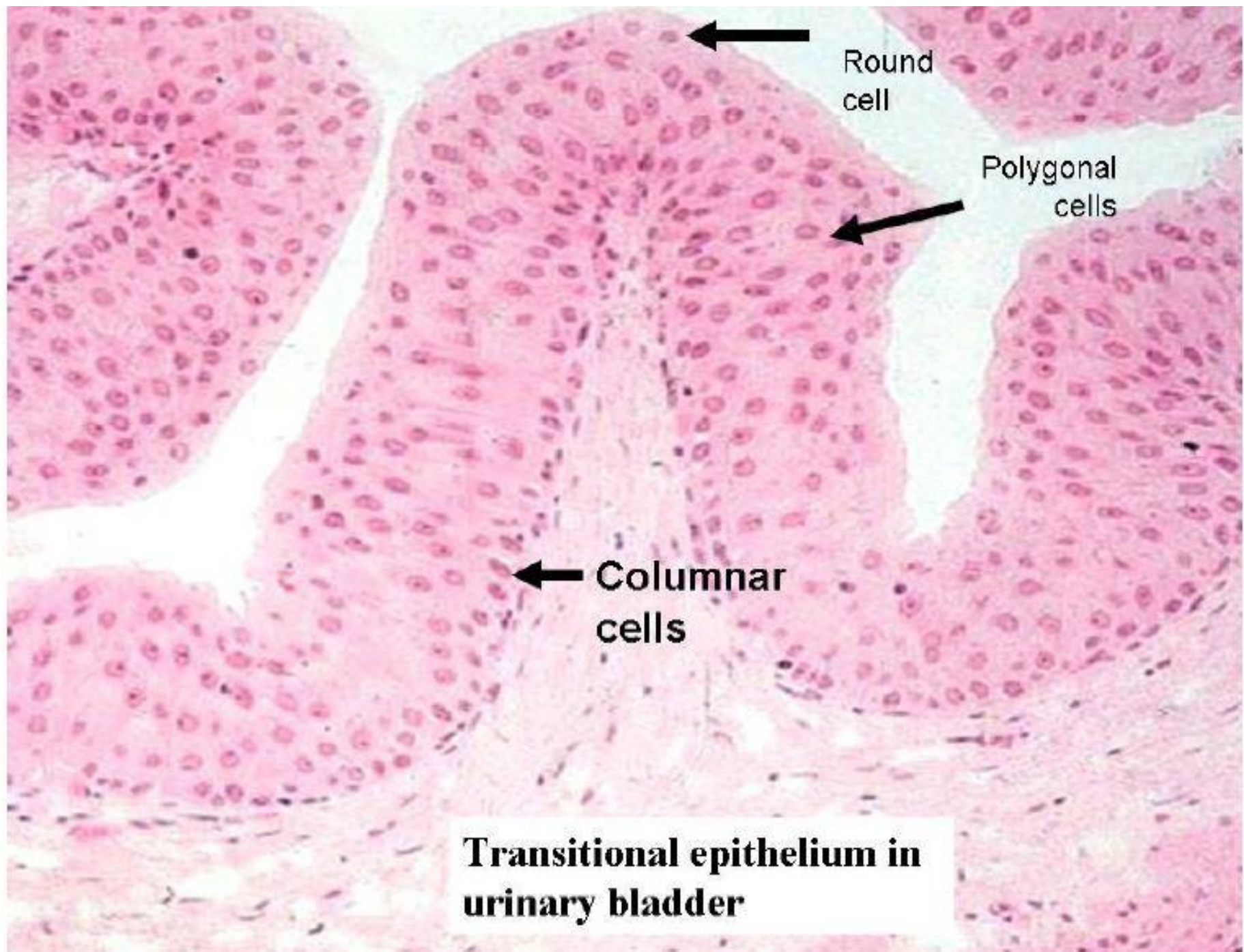

Round
cell

Polygonal
cells

Columnar
cells

**Transitional epithelium in
urinary bladder**

4 – mucous acini and mixed acini:



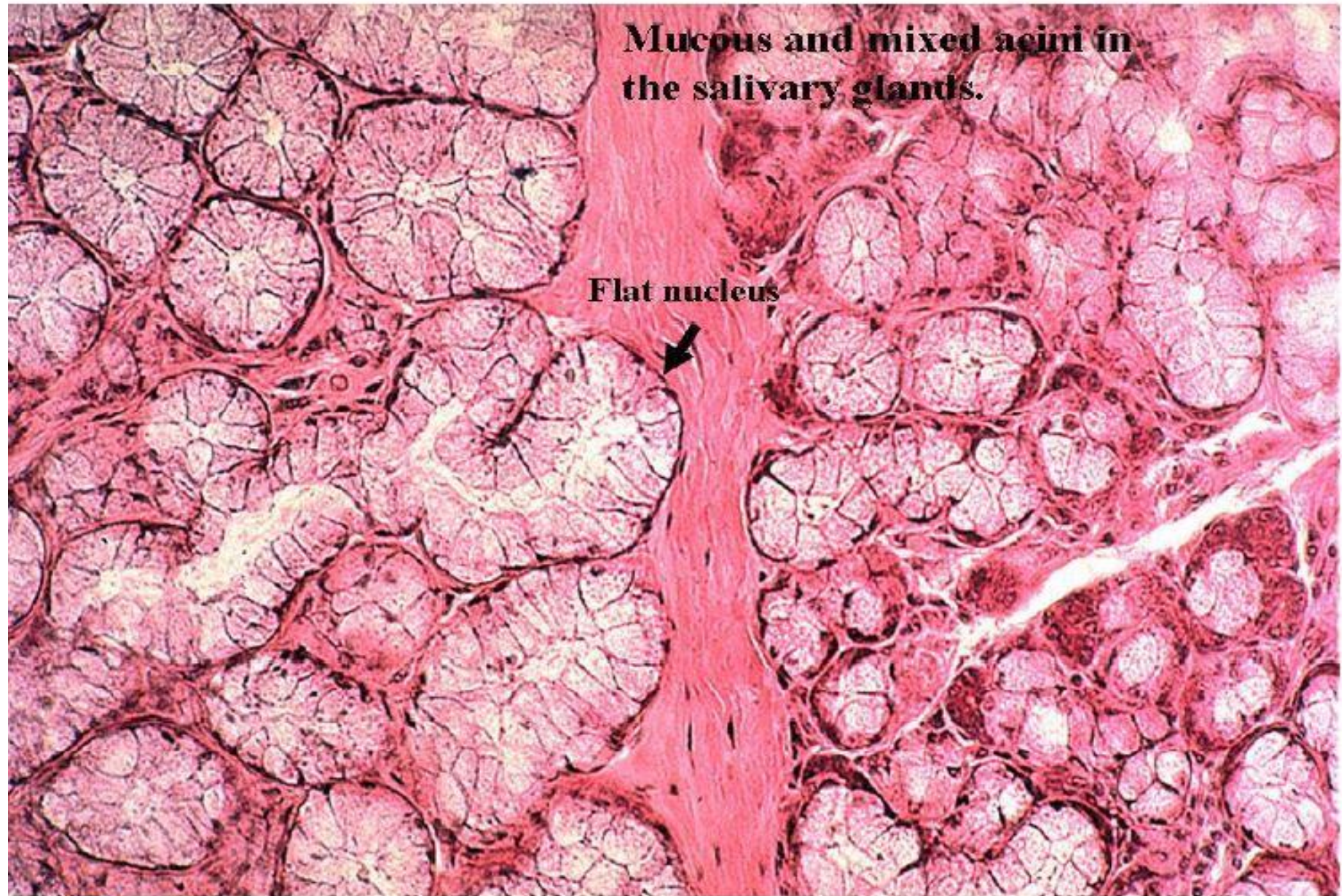

5 – Serious acini:

Serous acini in the pancreas

