Practical Histology Notes Cardiovascular

**Dr/ Sahar Mohamed Gebril
Lecturer Histology
Sohag faculty of Medicine**

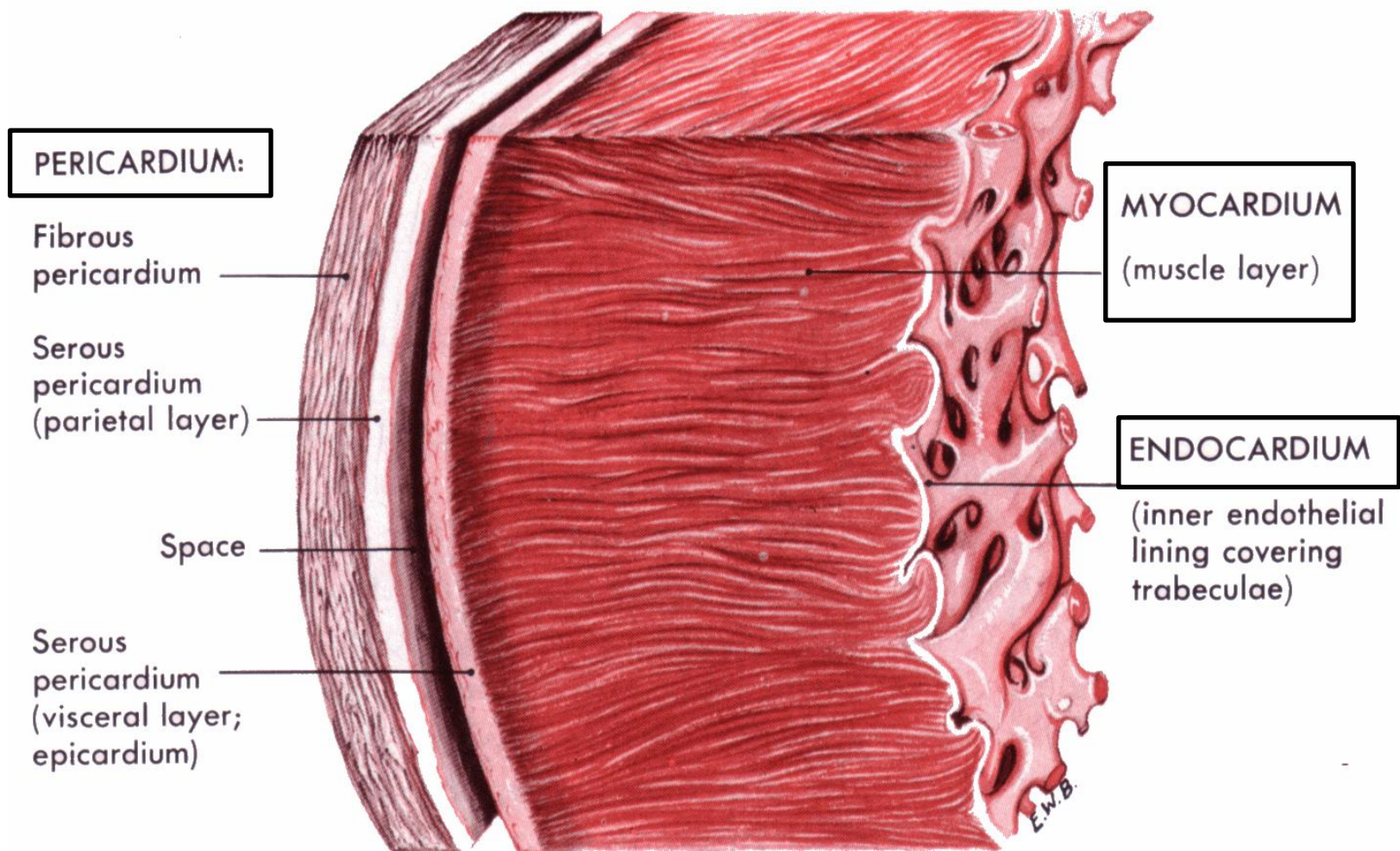

Section of the heart wall showing the components of the outer pericardium (heart sac), muscle layer (myocardium), and inner lining (endocardium).

Cardiac wall structure



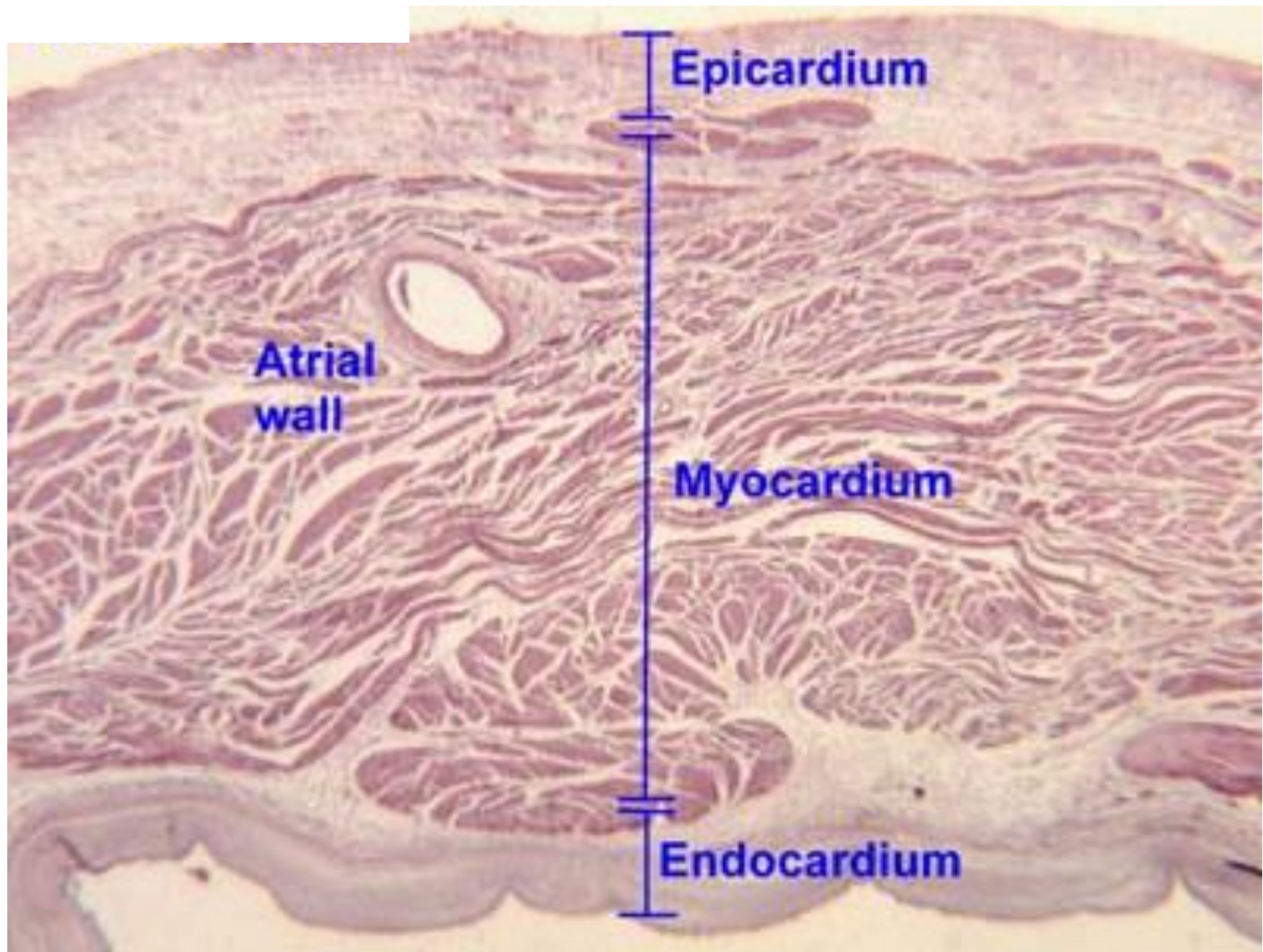

Cardiac wall structure

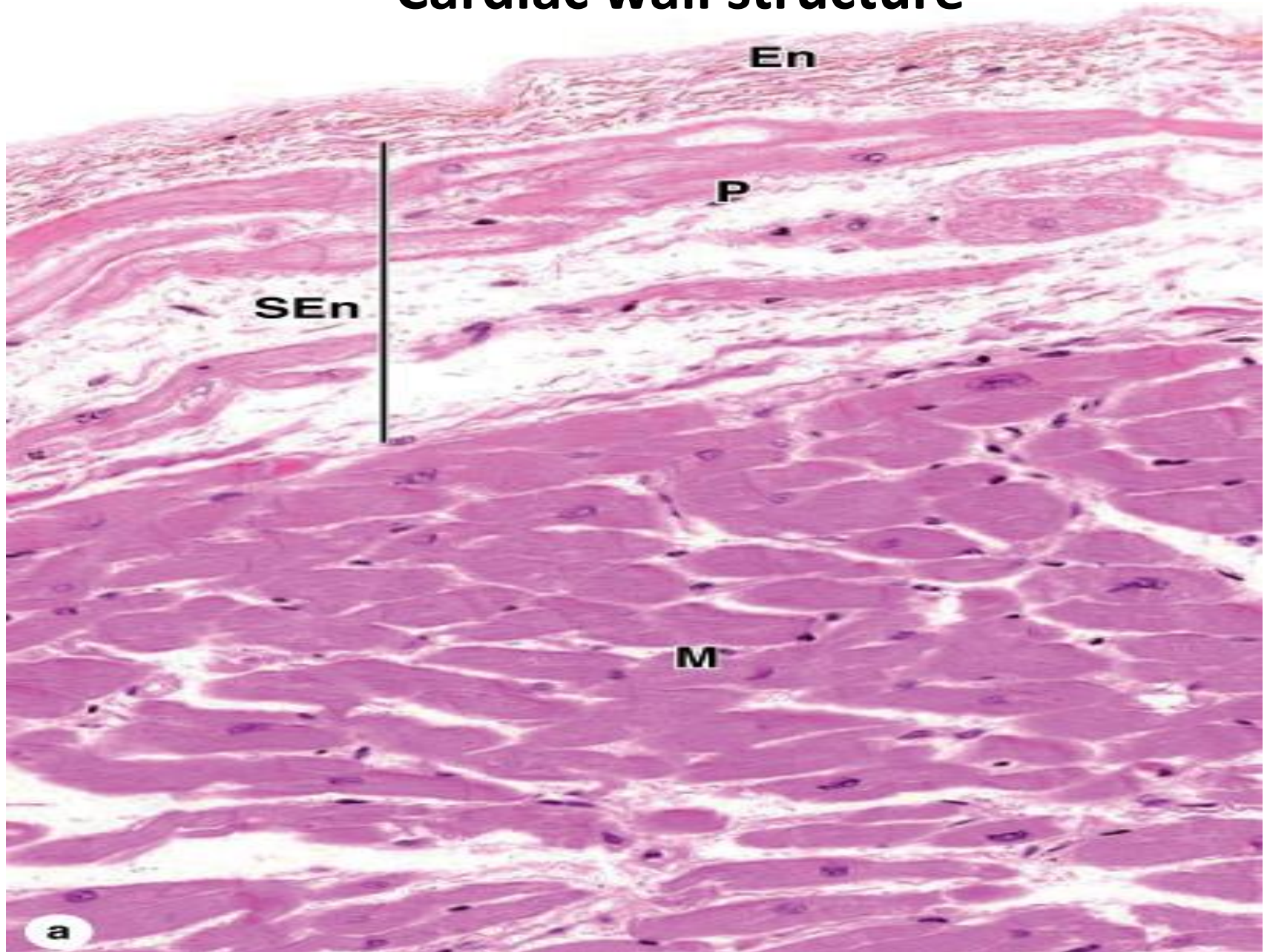

Cardiac muscles and Purkinje fibers

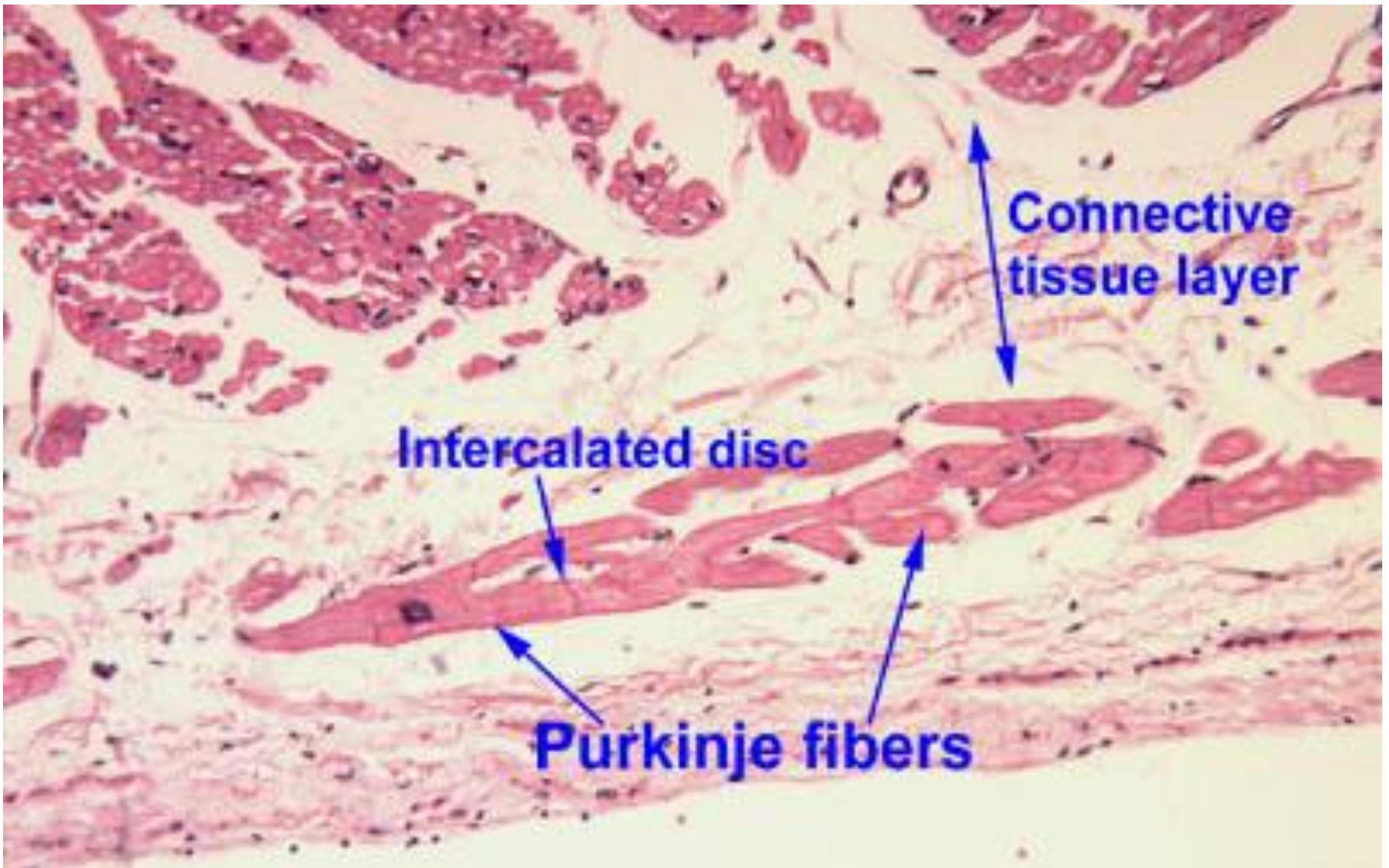

Cardiac muscles and Purkinje fibers

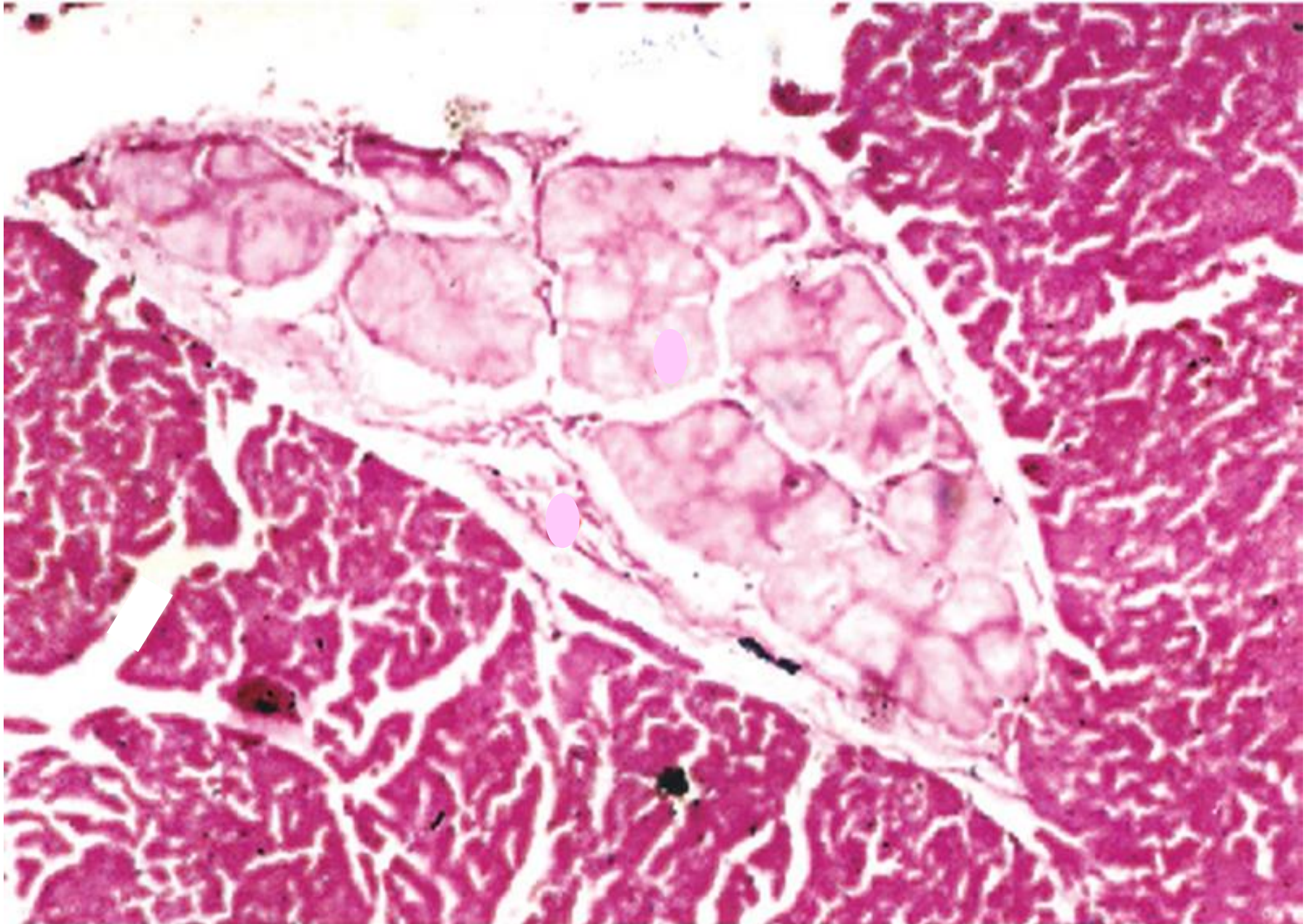

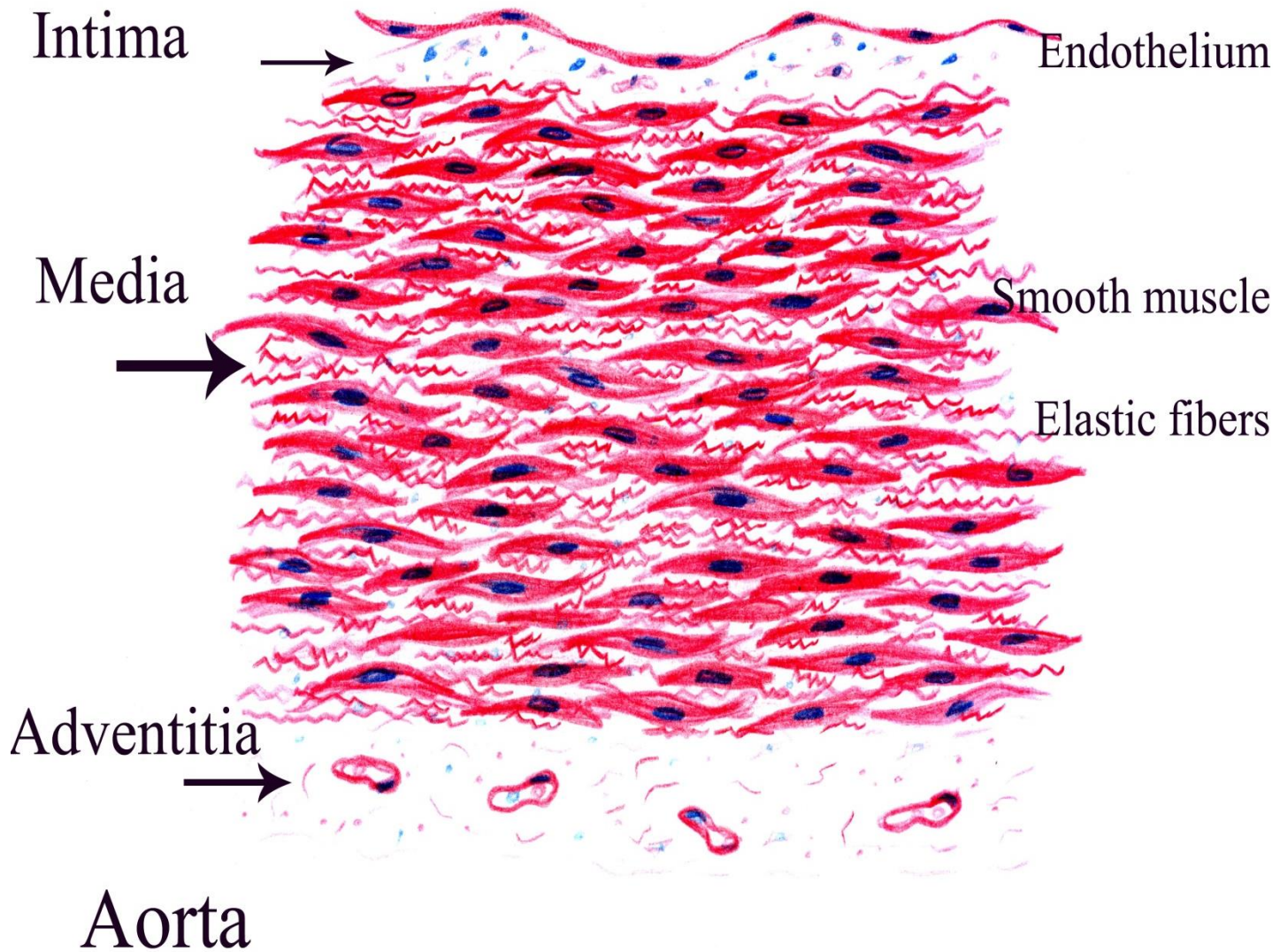

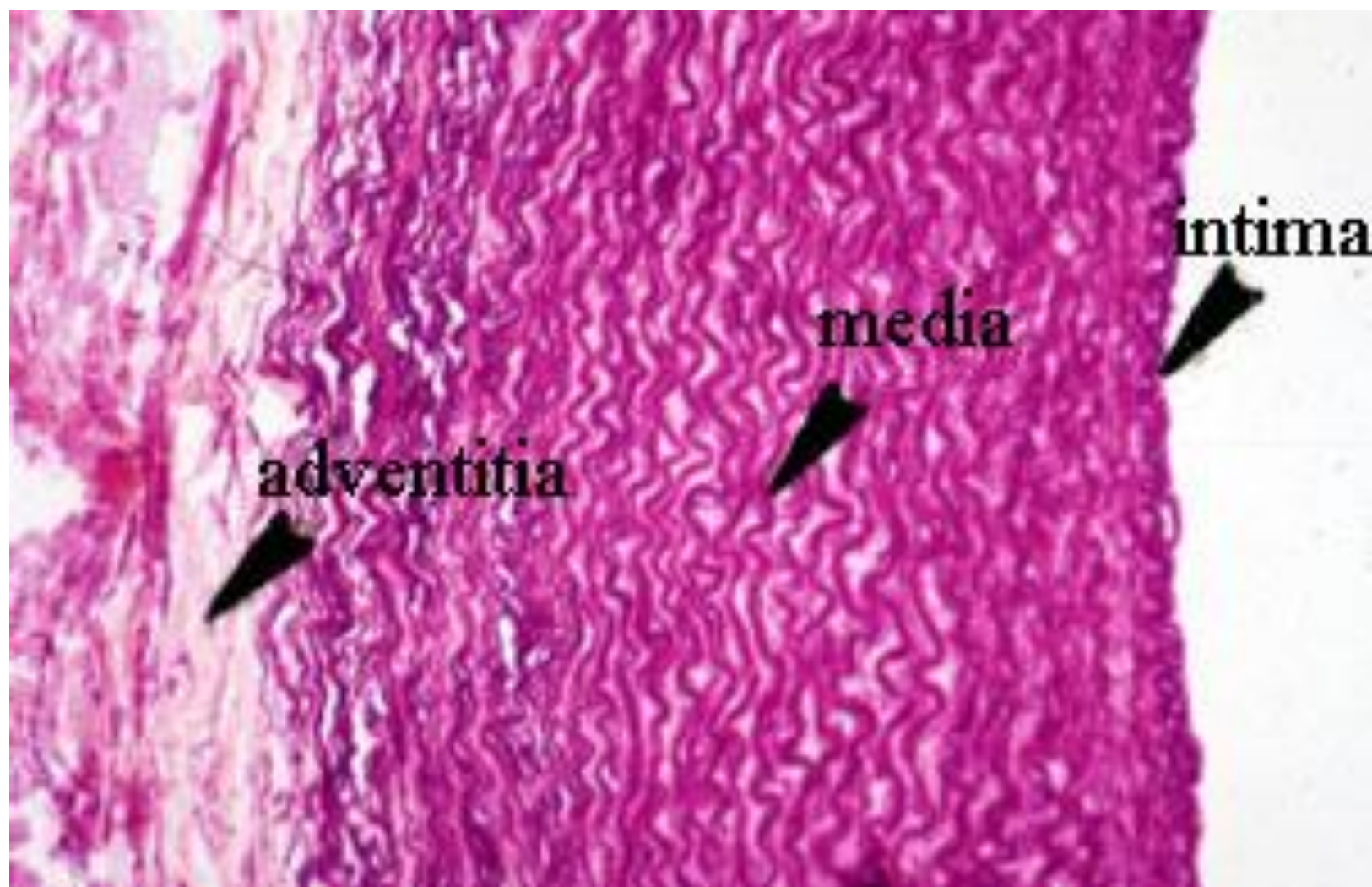

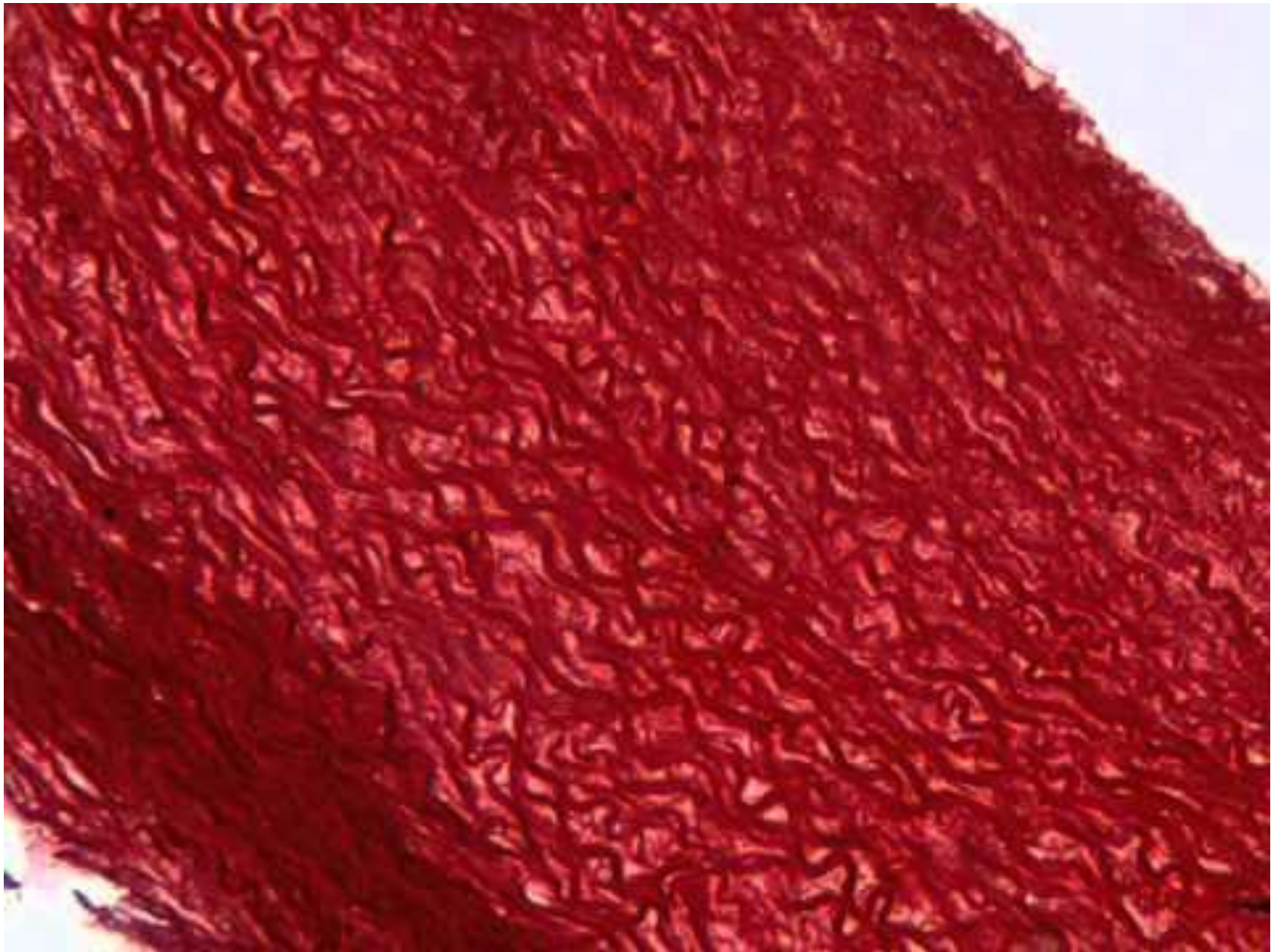

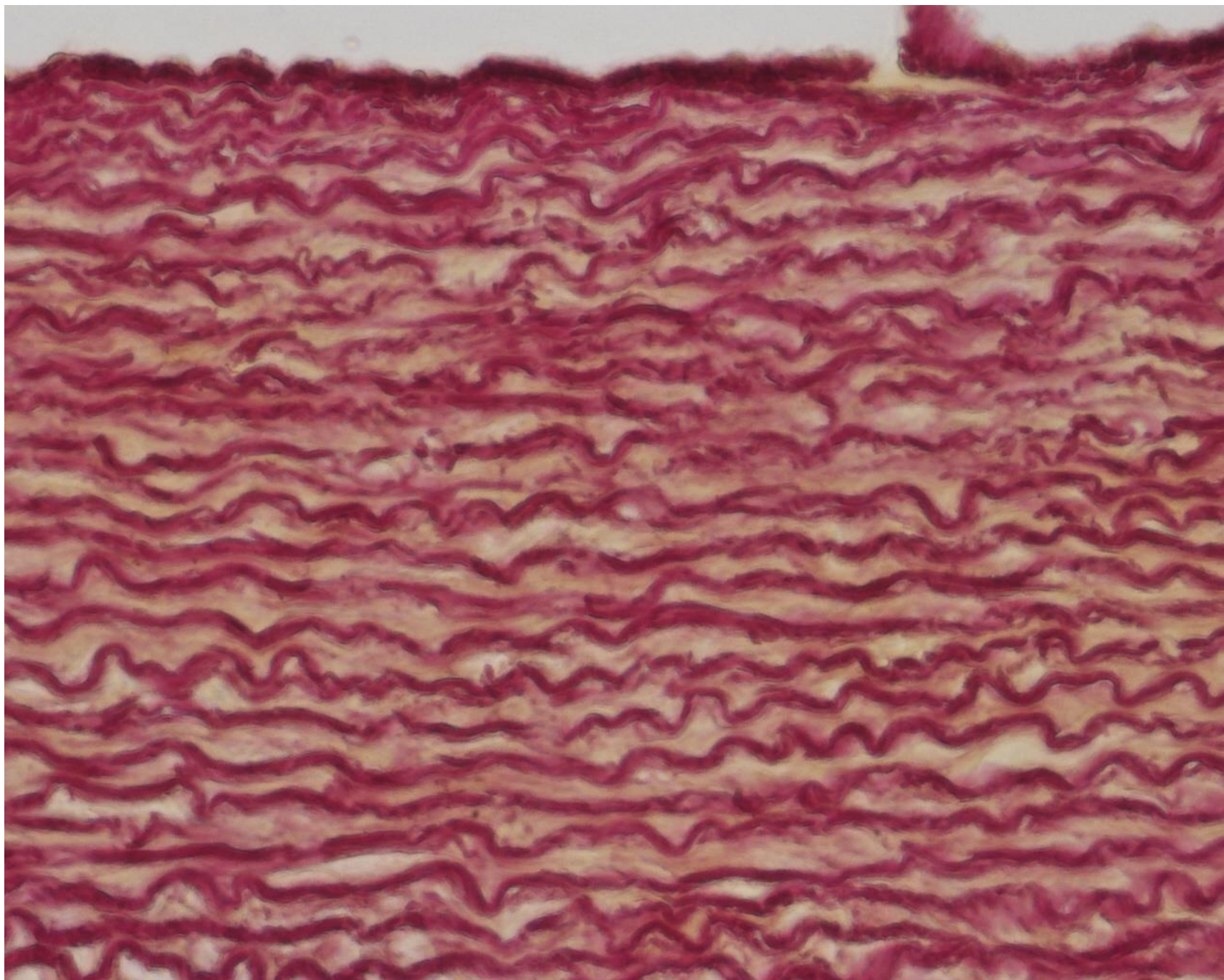

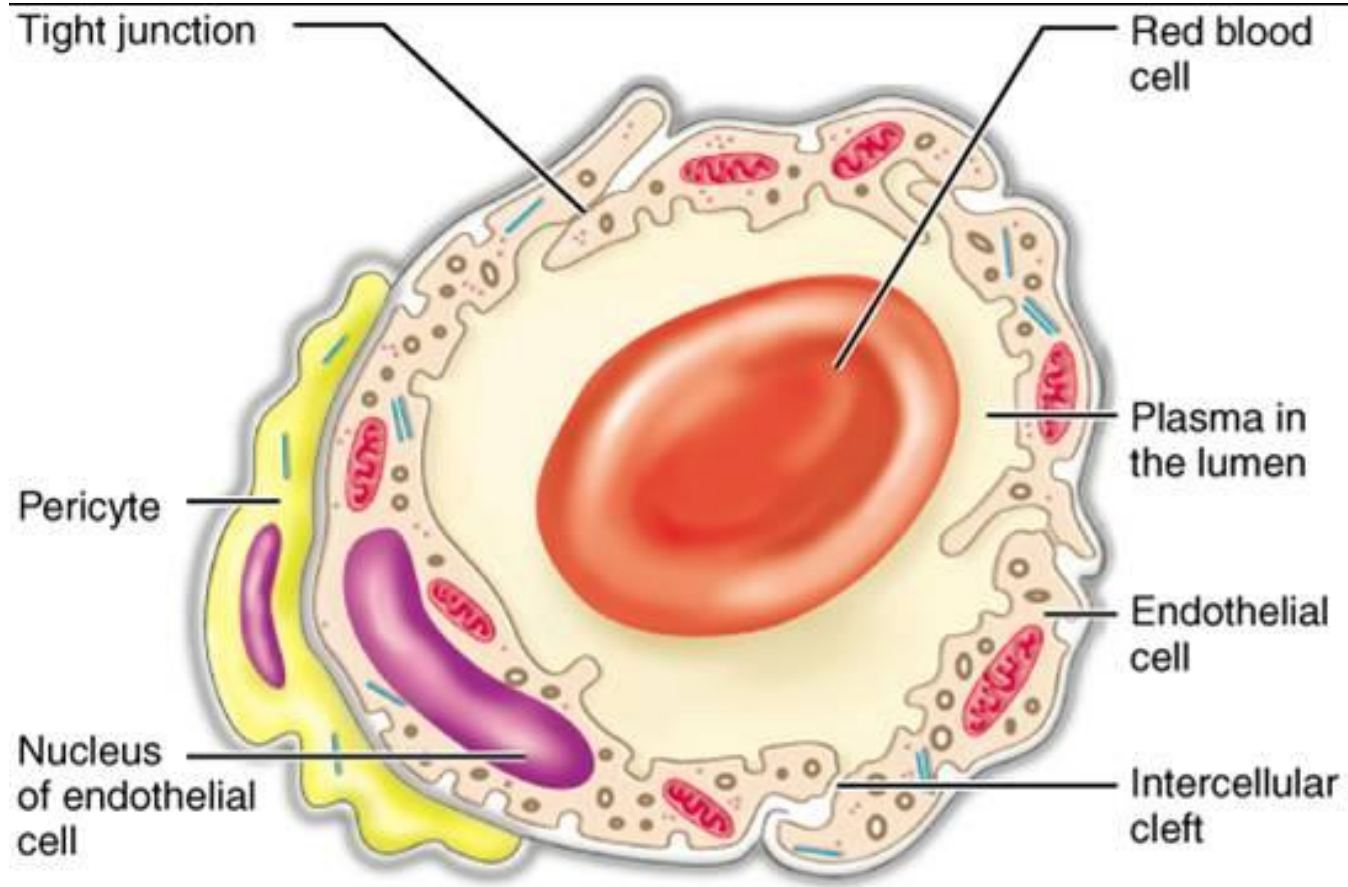

Capillary Endothelial cell

