

Sohag university
Faculty of Medicine
Histology department

Block HEM-210

Haematology

Practical histology revision

Prepared by

Prof. Dr nesreen gamal

Dr. Sherine Ahmed

1- Lymph node



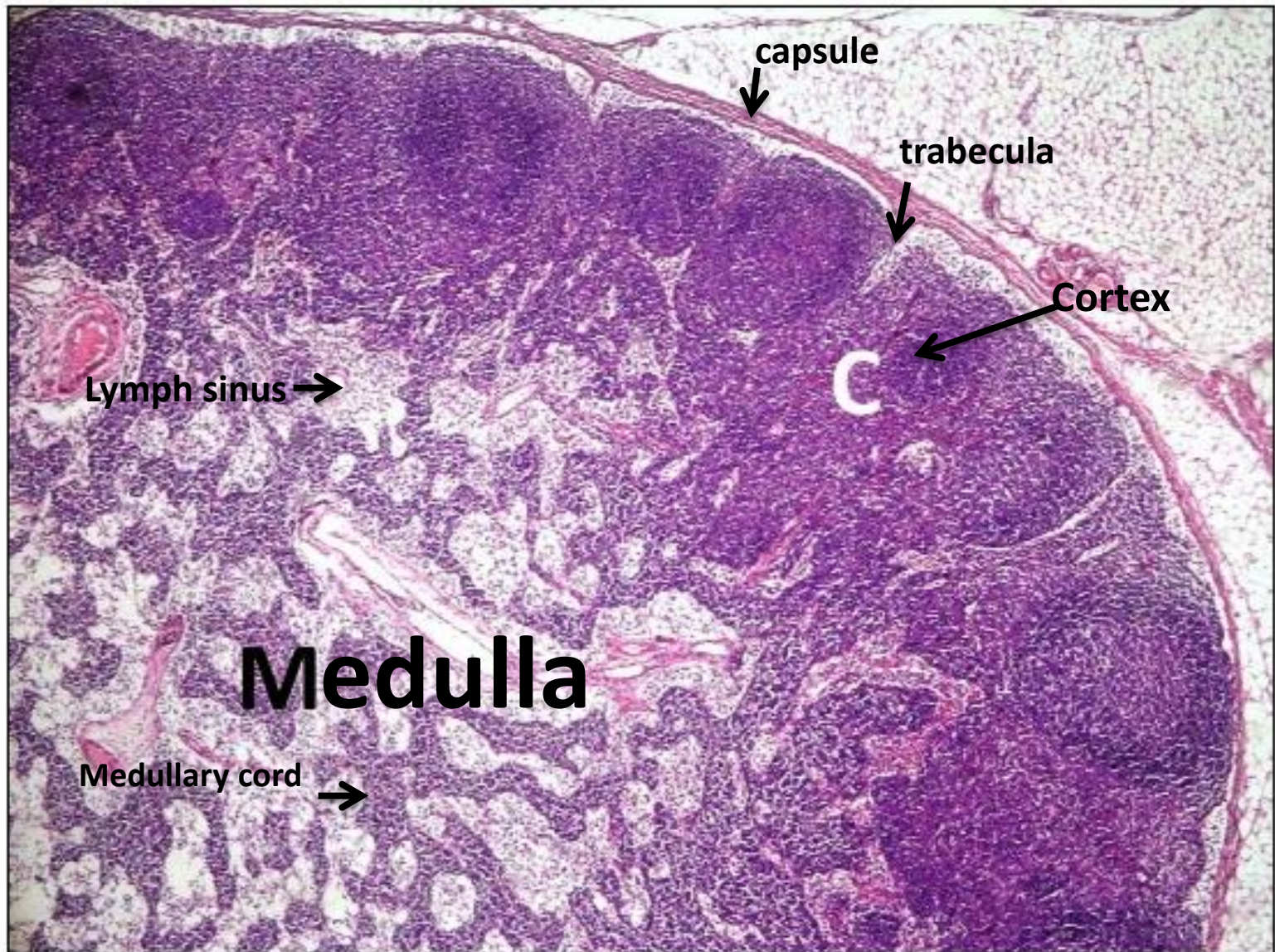

2. LYMPH NODE



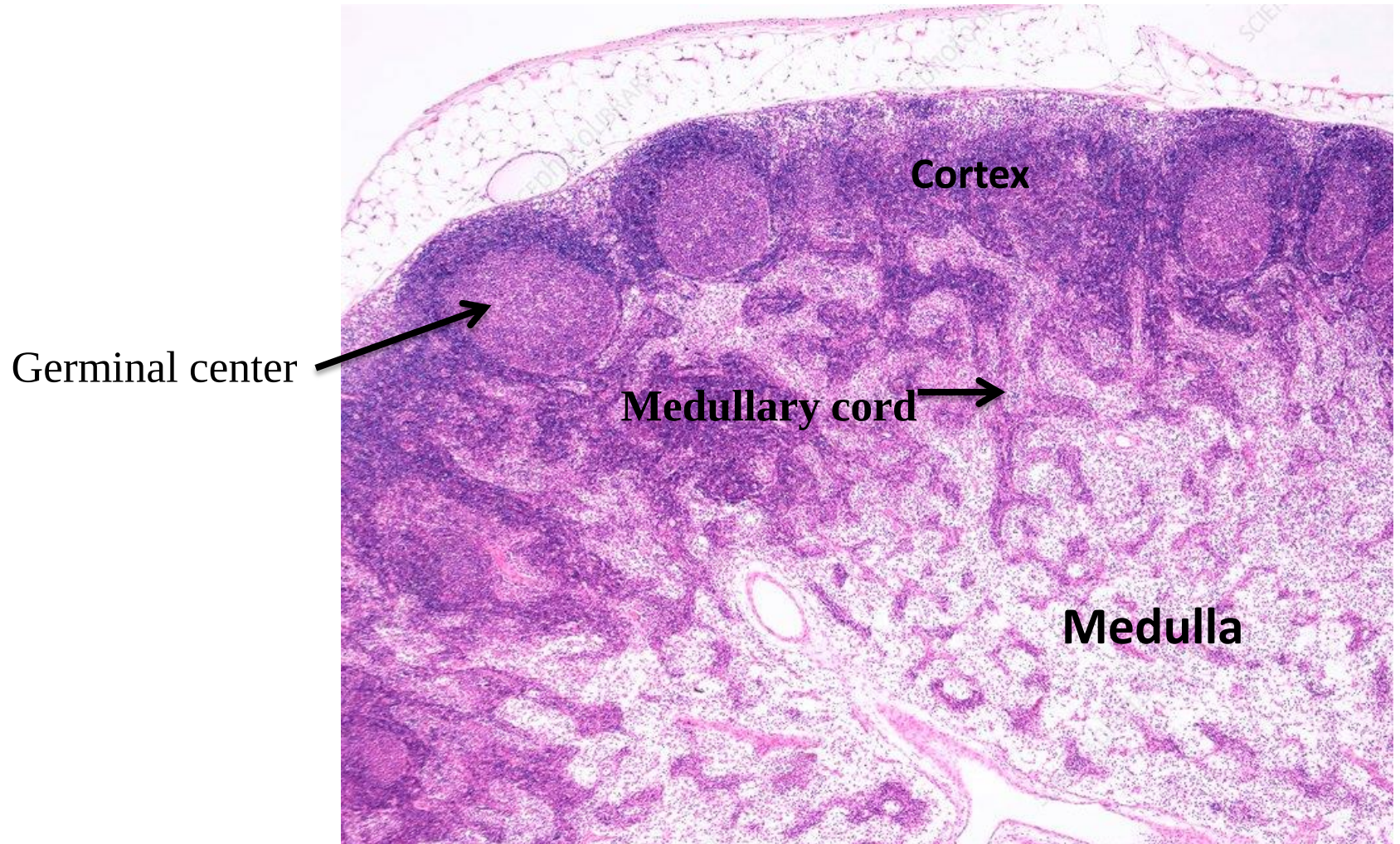

3. THYMUS

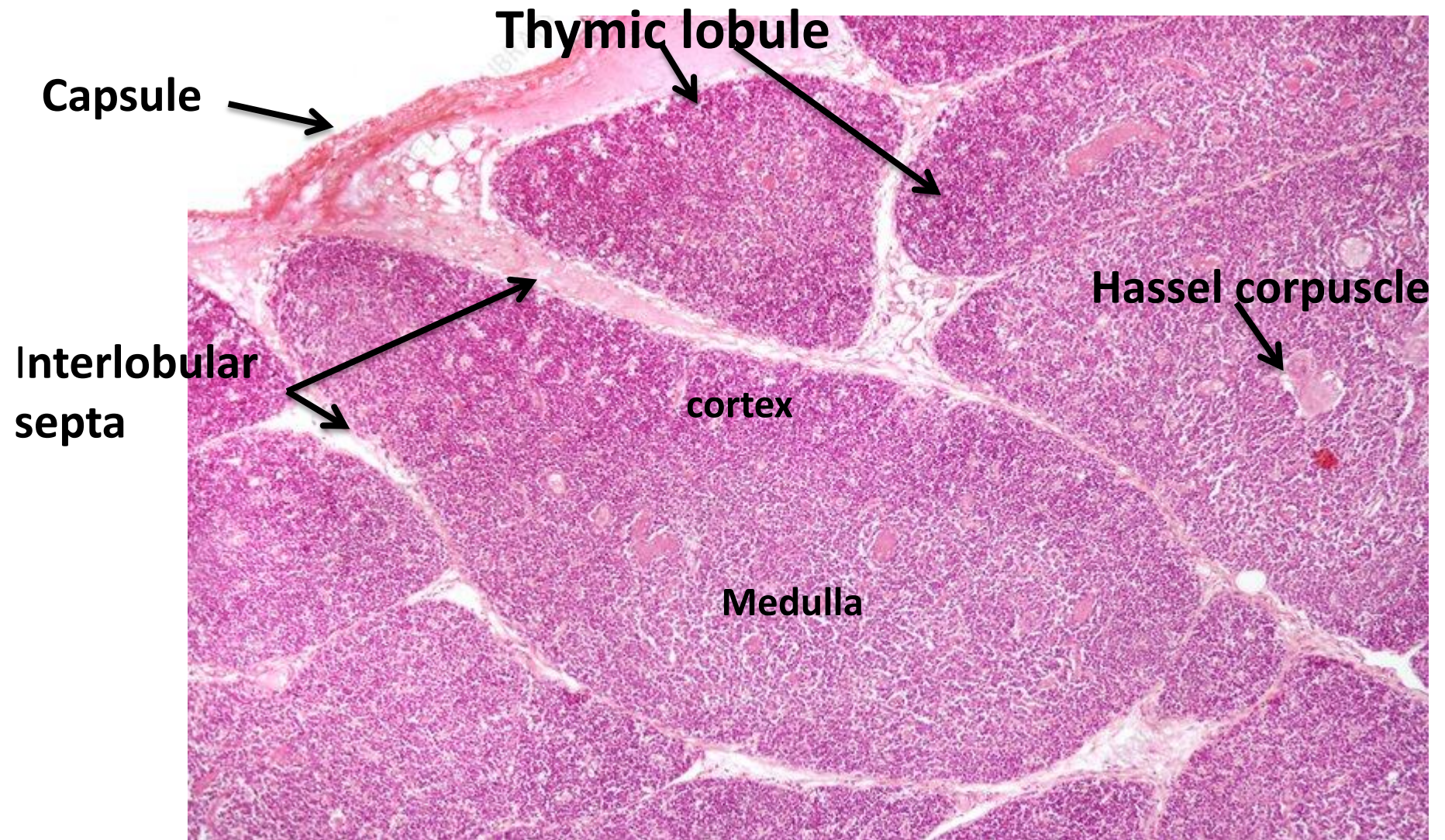

4. THYMUS

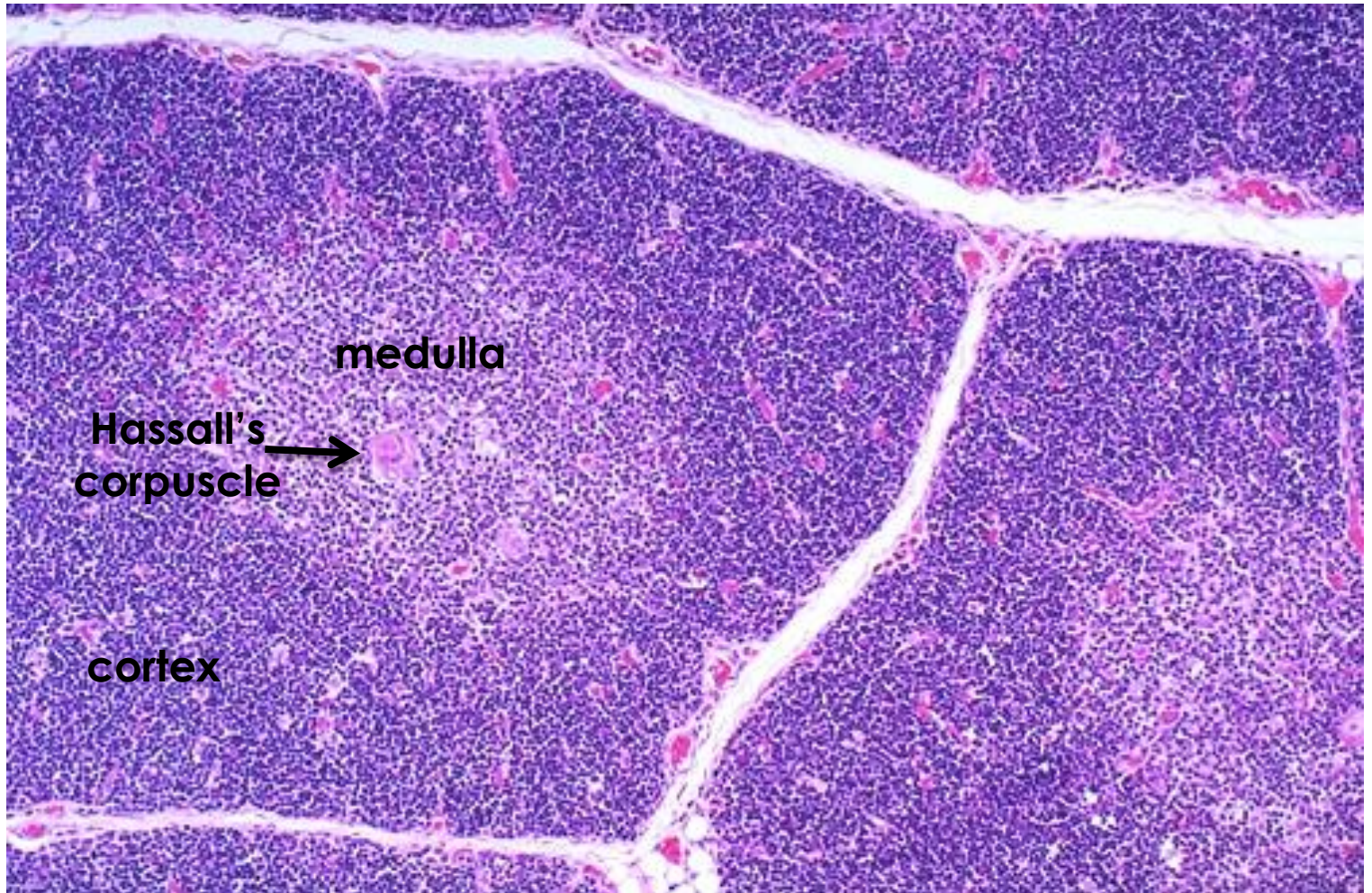

5. SPLEEN

- 1- CAPSULE
- 2- White pulp
- 3- Red pulp



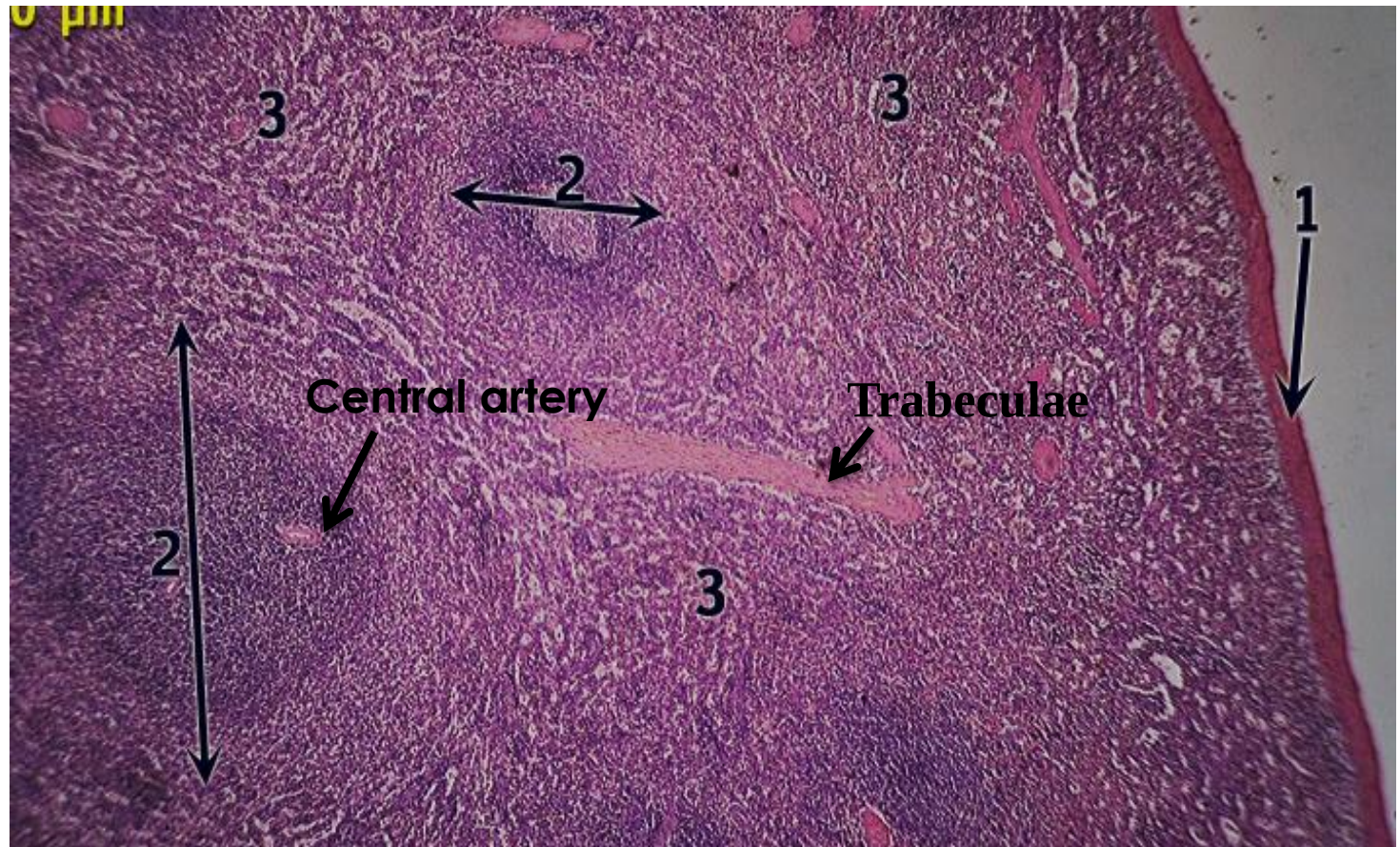

6. SPLEEN



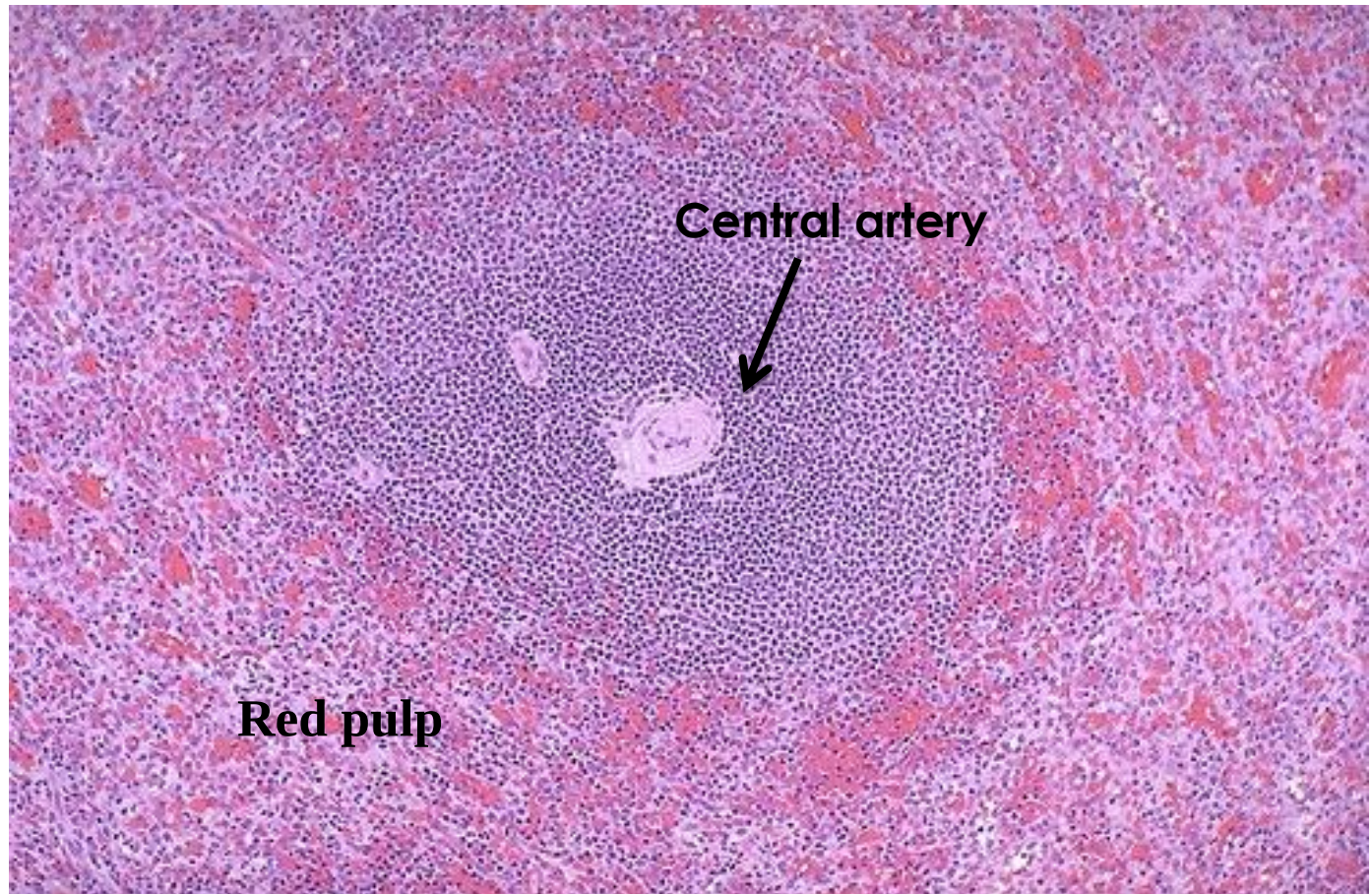

7. Blood film



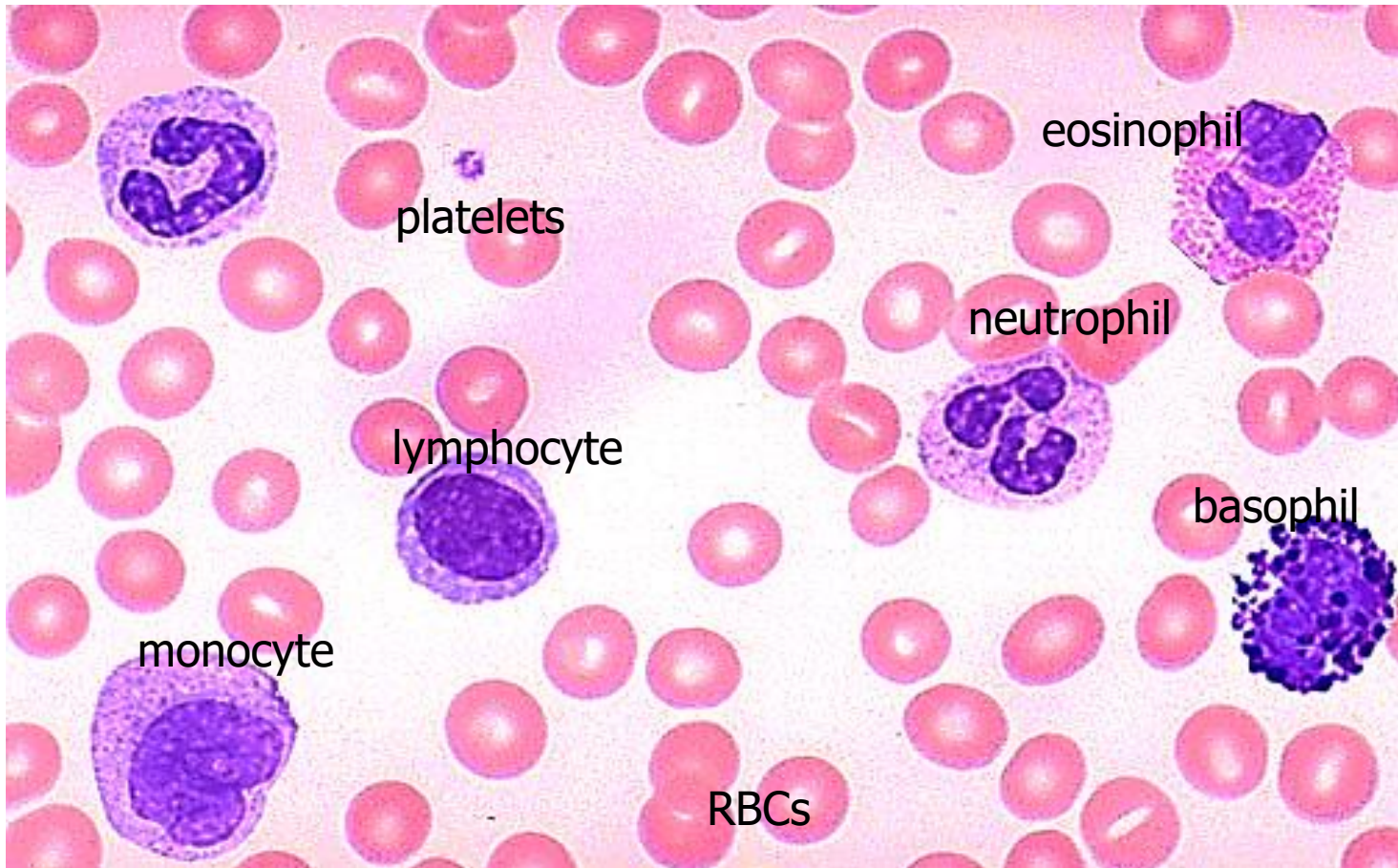

8. NEUTROPHIL



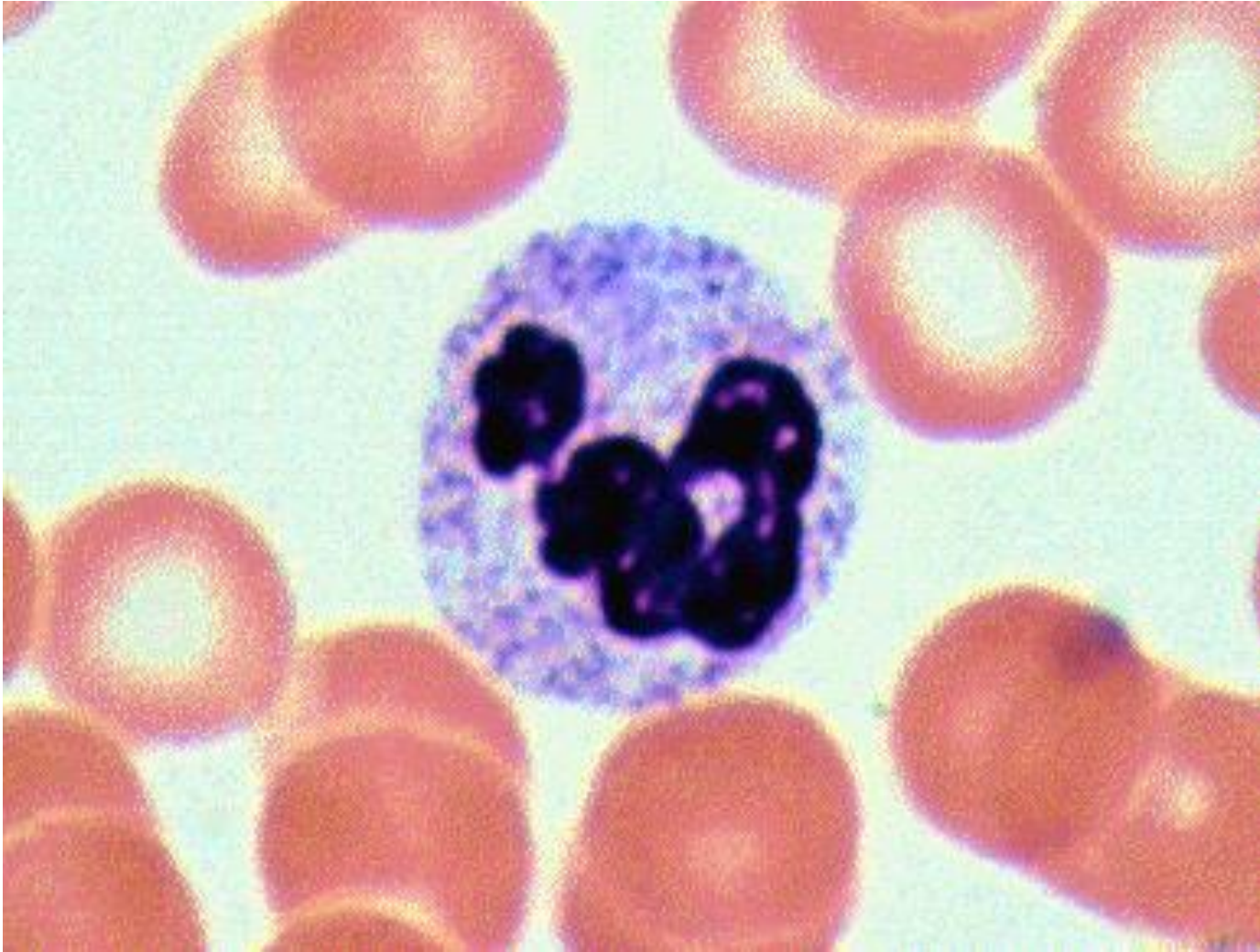

9. BASOPHIL



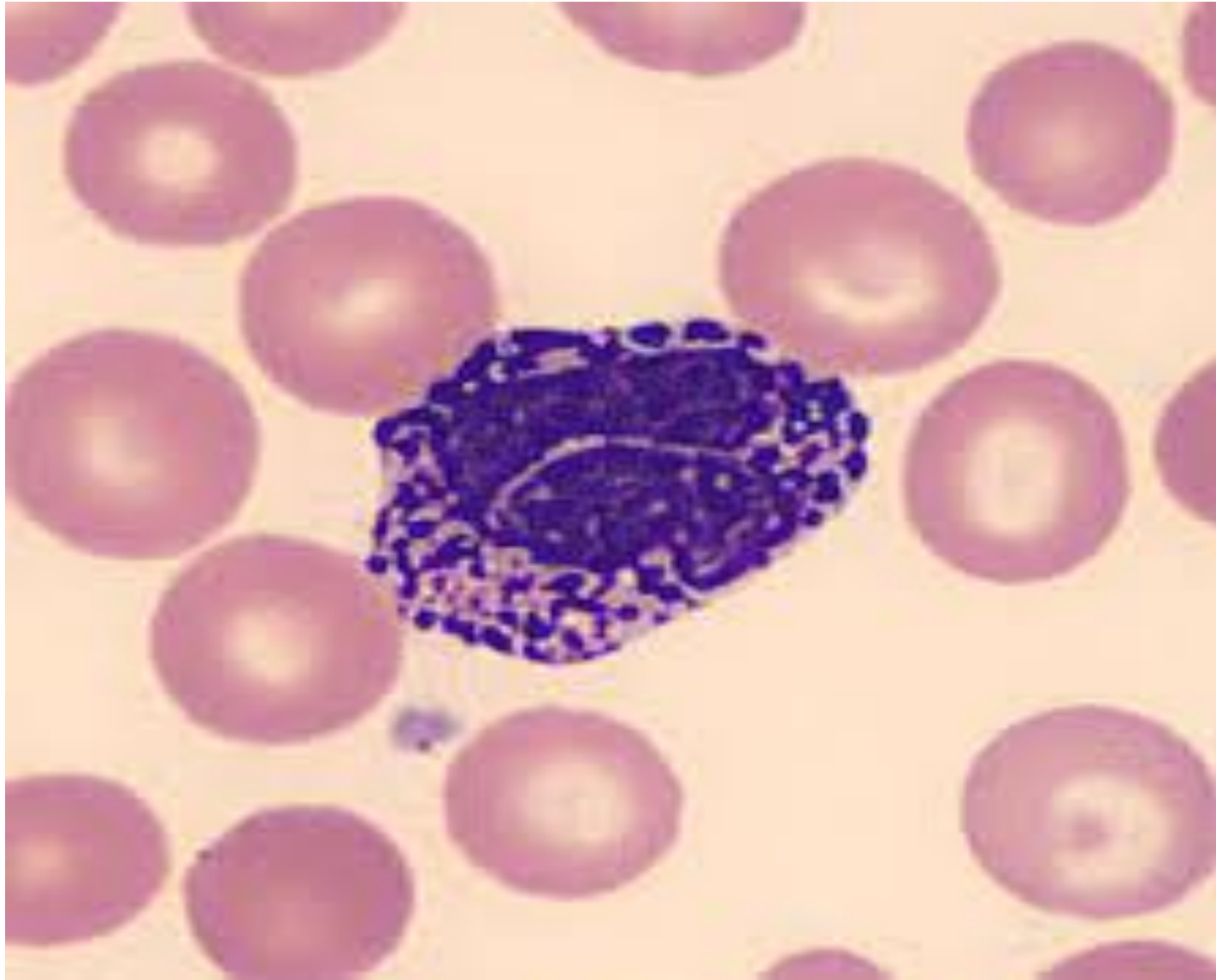

10. EOSINOPHIL



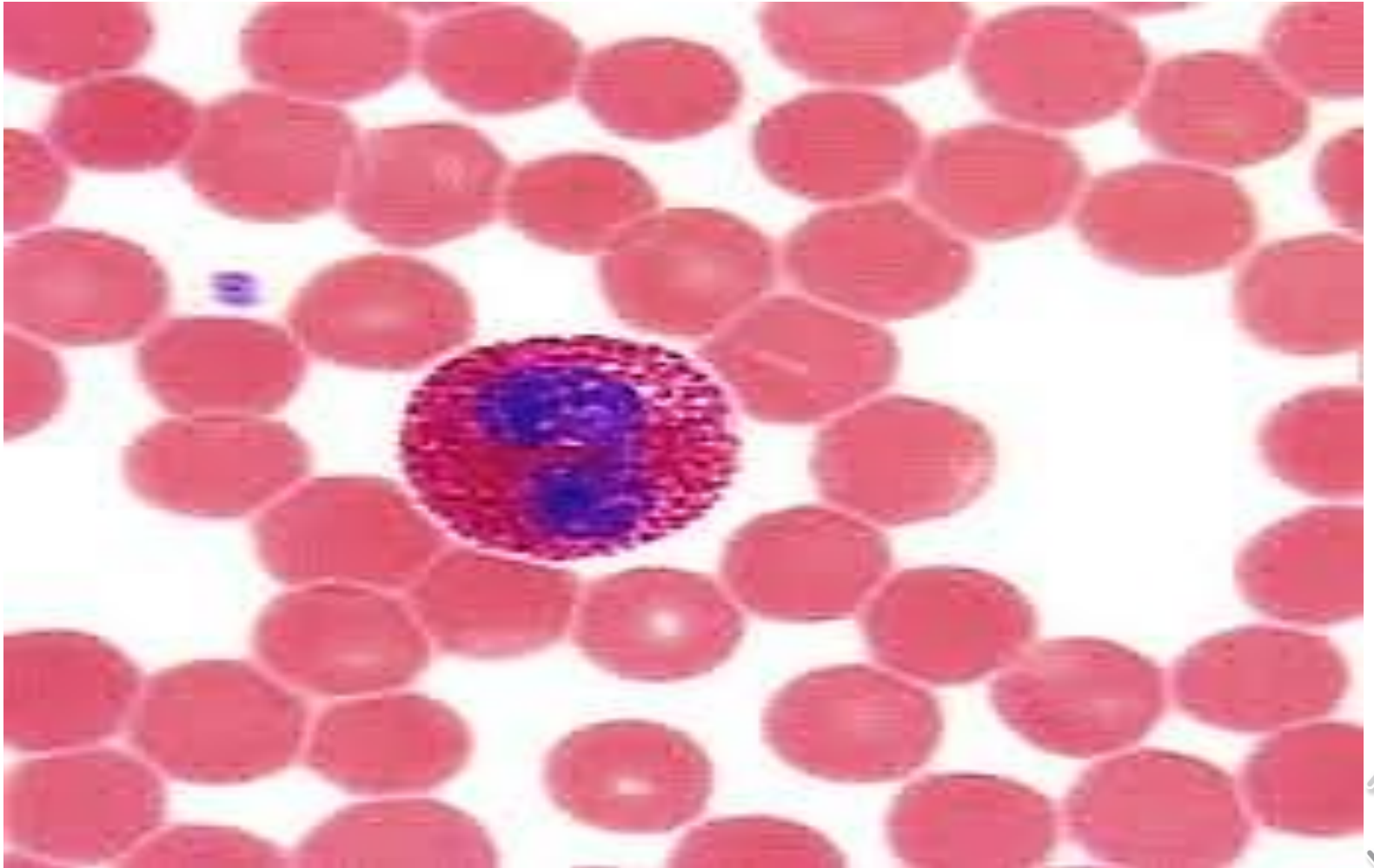

11. Monocyte



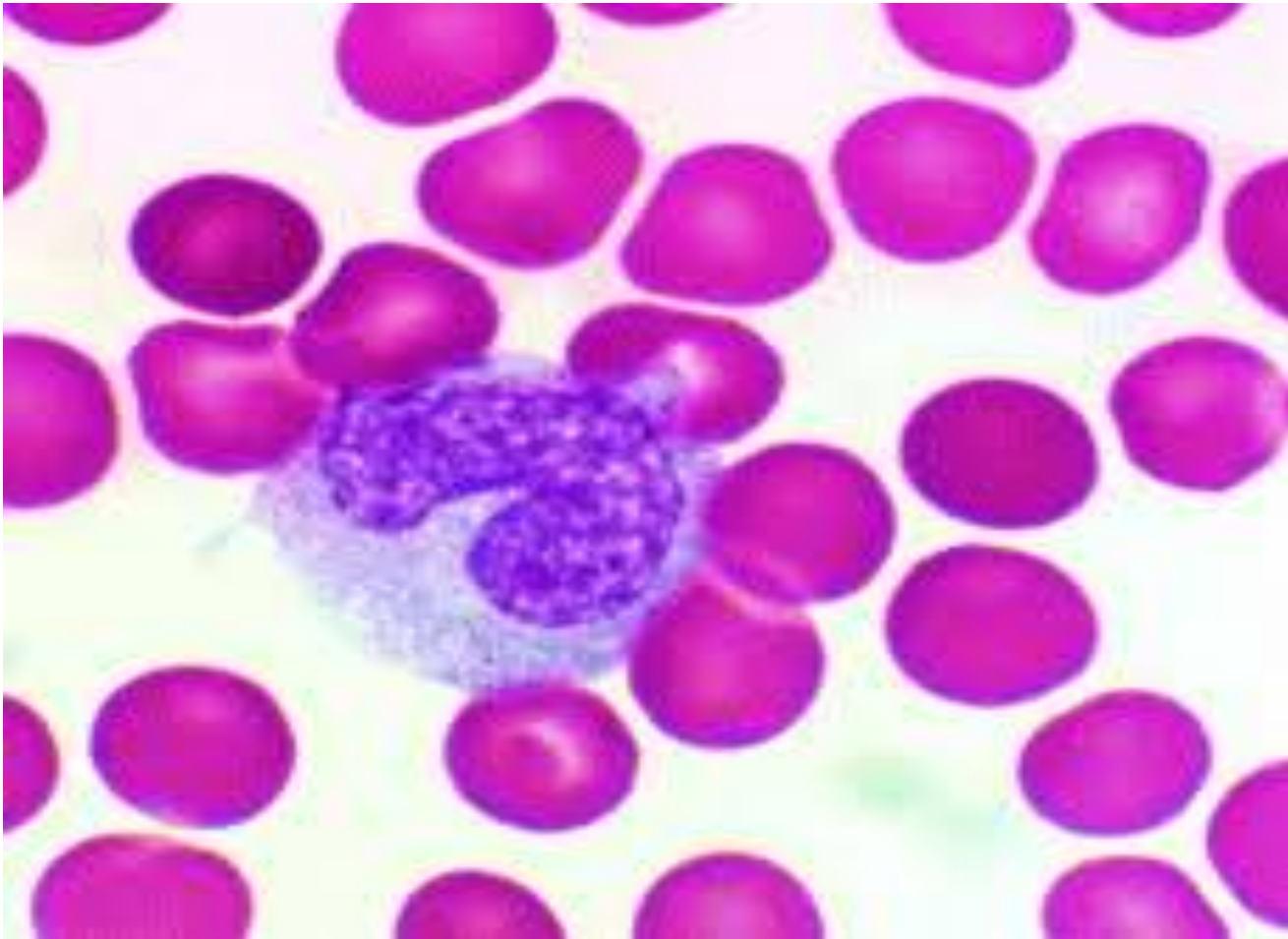

12. Lymphocyte



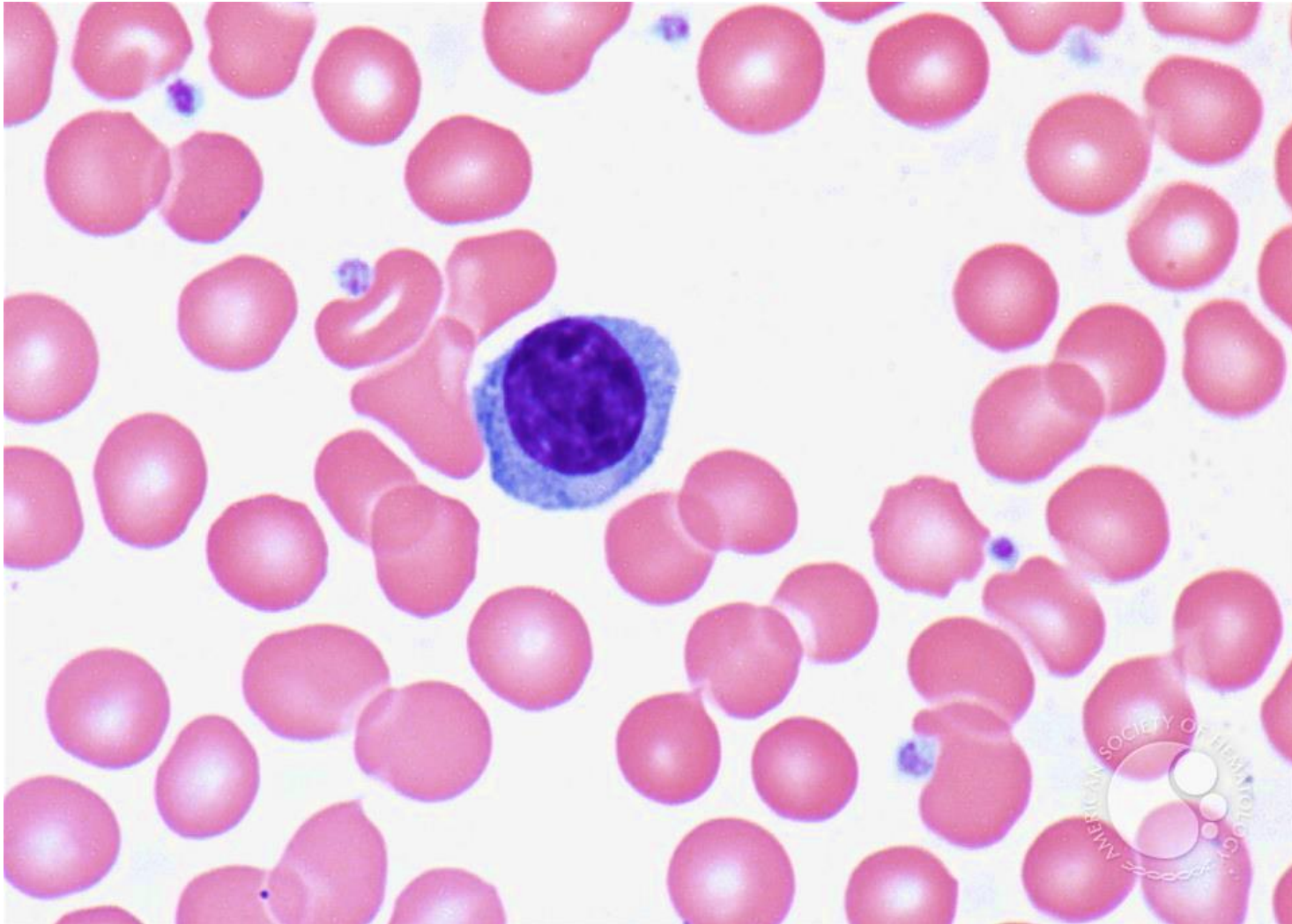

13. Bone marrow smear -

